Radiography of the rabbit thorax and abdomen



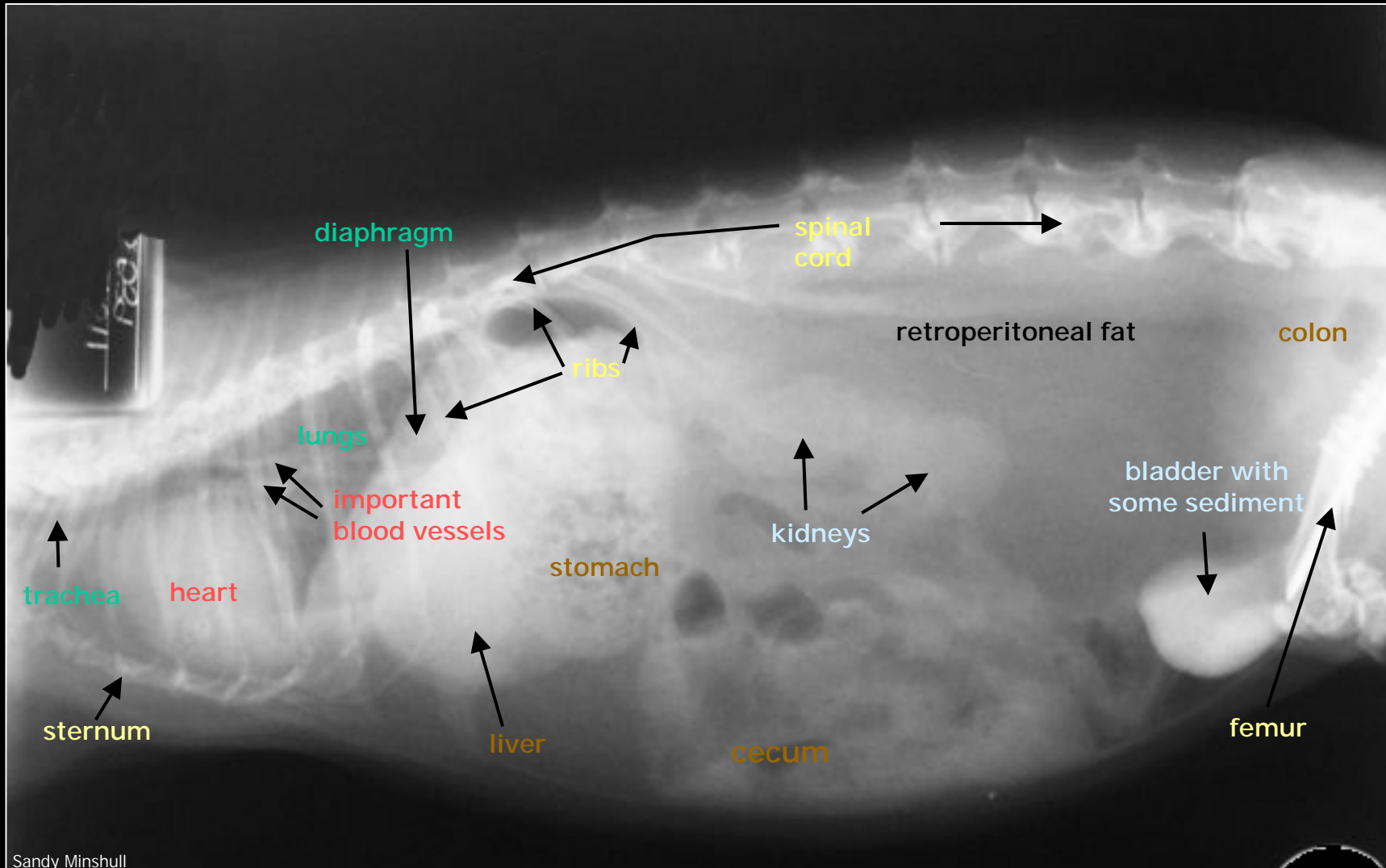

Sandy Minshull

The information on this page may not be reproduced, or republished on another webpage, website, or elsewhere.