Ventrodorsal radiography of the rabbit thorax and abdomen



Hunny Bunny



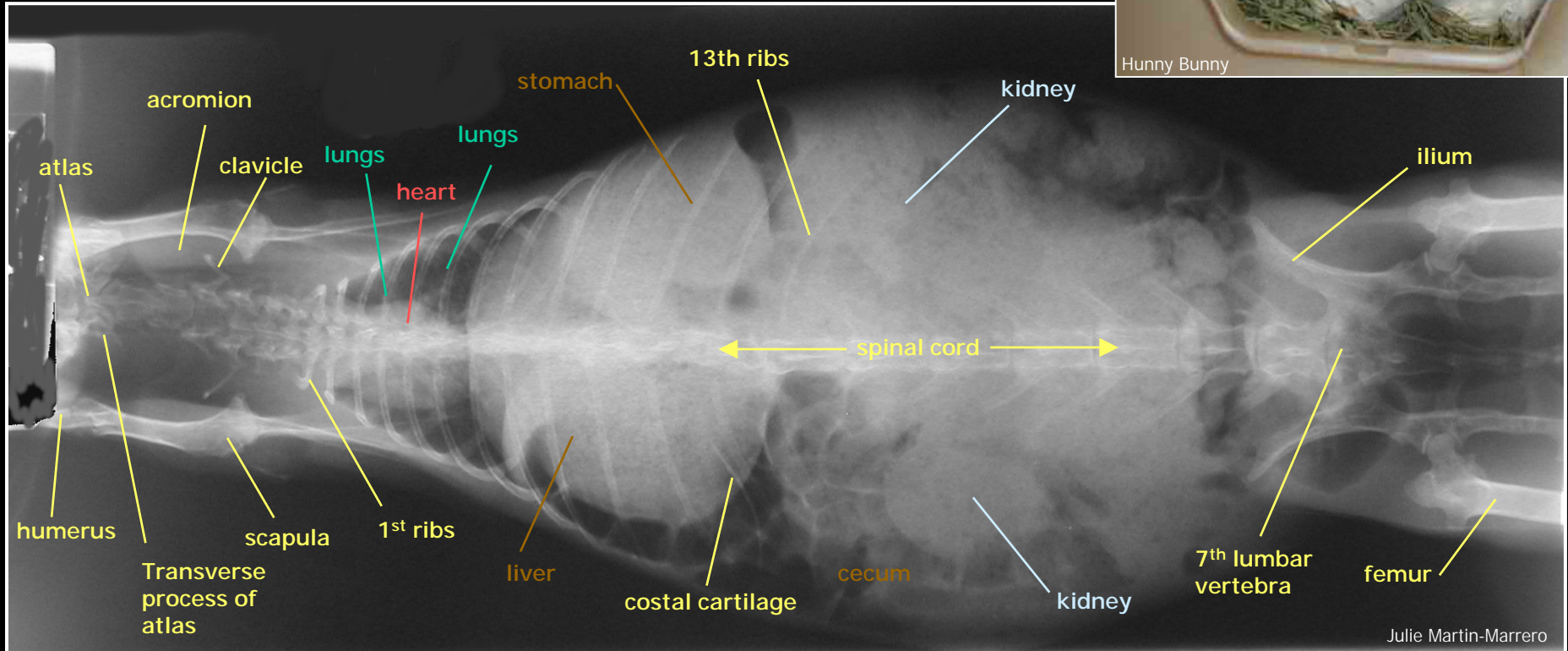

Julie Martin-Marrero