# Ventrodorsal radiography of the lumbar, sacral and caudal region



Hunny Bunny



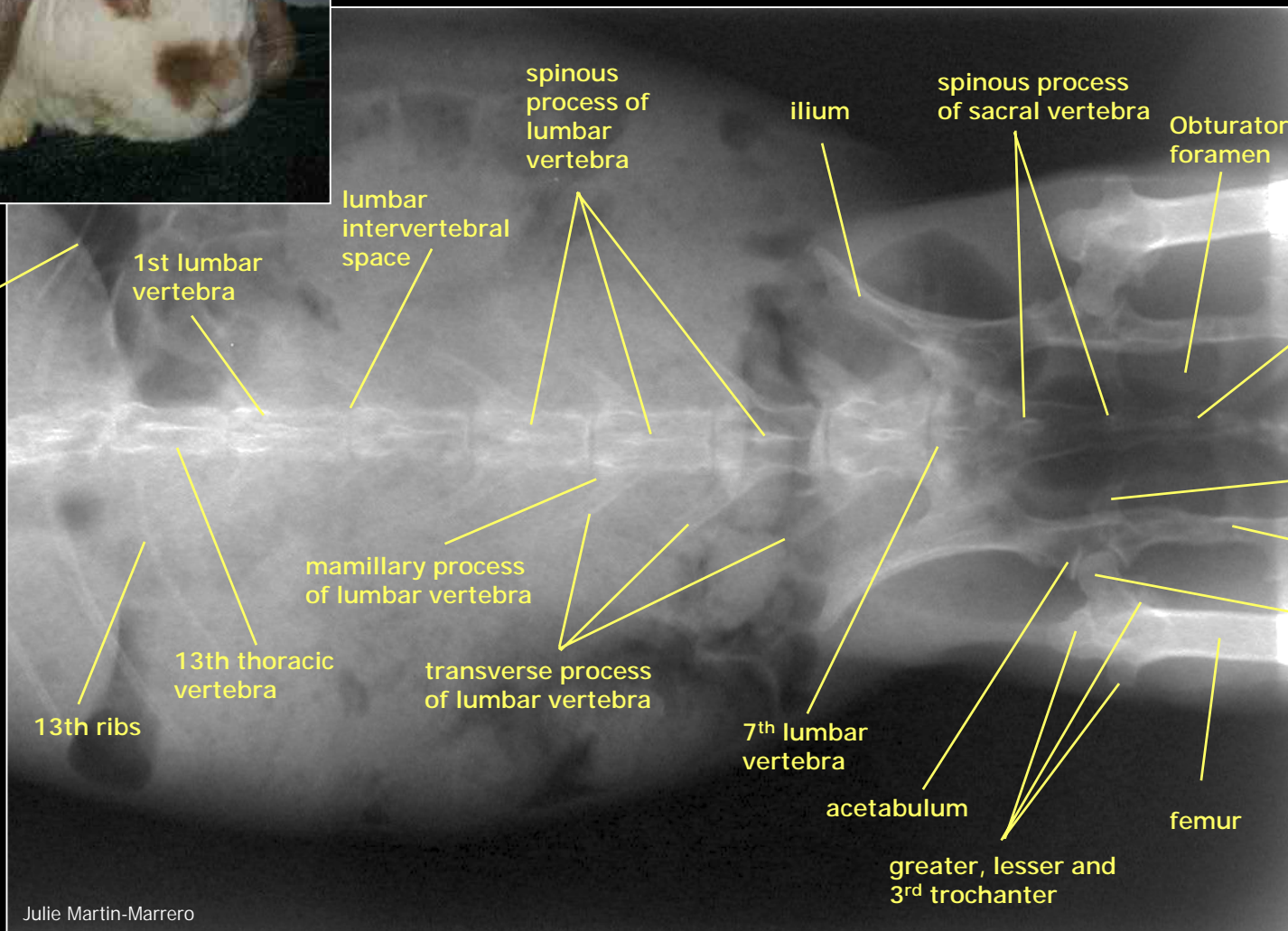

Julie Martin-Marrero

The information on this page may not be reproduced, or republished on another webpage, website, or elsewhere.