Dorso-ventral radiography of a rabbit with gastric distention



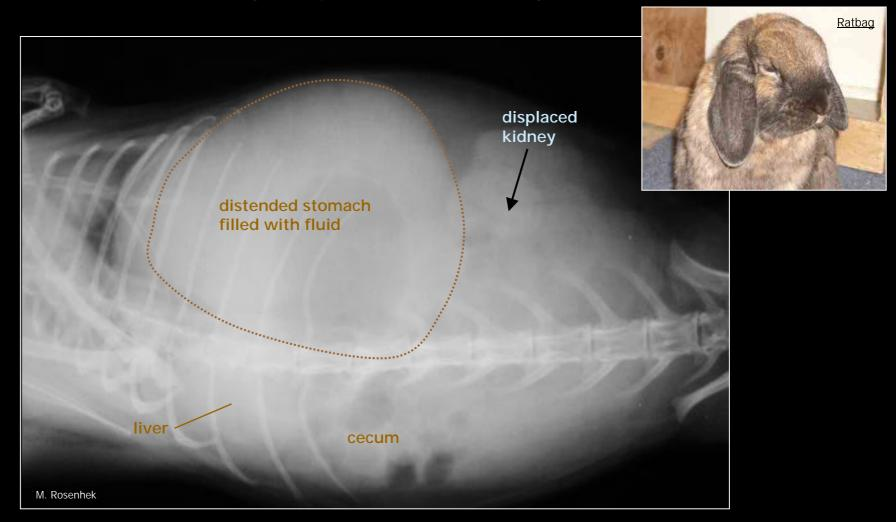

The information on this page may not be reproduced, or republished on another webpage, website, or elsewhere. Copyright © 2003-2009 MediRabbit.com