<u>Ventro-dorsal radiography of the thorax and abdomen</u> of a healthy rabbit



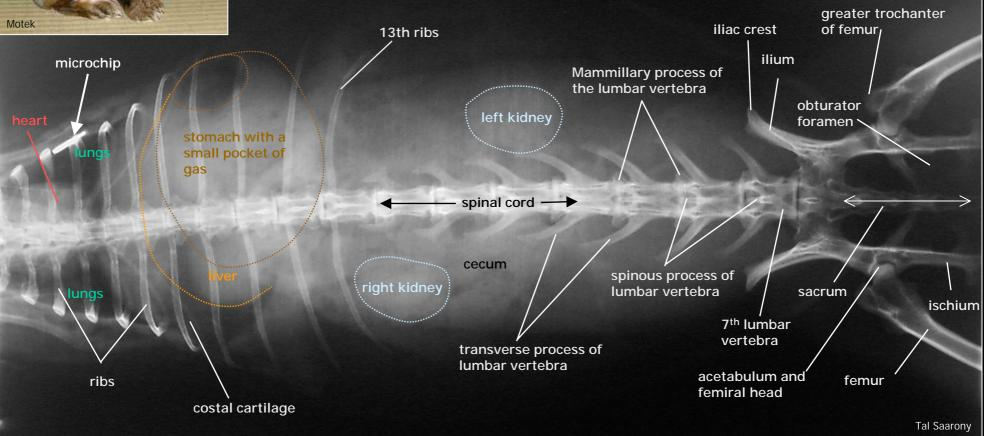

The information on this page may not be reproduced, or republished on another webpage, website, or elsewhere.

Copyright © 2003-2009 MediRabbit.com